www.jsstd.org

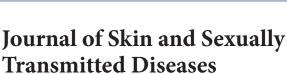



Article in Press

# Neutrophilic dermatosis of dorsal hands: A unilateral presentation

Anju Joseph<sup>1</sup>, Thankappan Thonduparampil Pappen<sup>1</sup>, Balachandran Parapattu Kunjukunju<sup>1</sup>, Leny Mathew<sup>1</sup>, Anjana Jayaprakash<sup>1</sup> <sup>1</sup>Department of Dermatology ,Venereology and Leprosy, Pushpagiri Institute of Medical Sciences and Research Centre, Thiruvalla, Kerala, India.

#### \*Corresponding author:

Case Report

Anju Joseph, Department of Dermatology, Venereology and Leprosy, Pushpagiri Institute of Medical Sciences and Research Centre, Thiruvalla, Kerala, India.

ScientificScholar<sup>®</sup> Knowledge is power

Publisher of Scientific Journals

anjujoseph5991@gmail.com

Received: 10 October 2023 Accepted: 12 December 2023 EPub Ahead of Print: 18 January 2024 Published:

**DOI** 10.25259/JSSTD\_57\_2023

Quick Response Code:



# ABSTRACT

A rare localized version of Sweet syndrome known as neutrophilic dermatosis of dorsal hands is characterized by bluish or hemorrhagic papules, bullae, and nodules on the dorsal hands. Cases have been associated with myeloproliferative disorders, malignancy, inflammatory bowel disease, and rheumatoid arthritis. We are reporting a case of a 39-year-old male presented with sudden onset hyperpigmented raised lesions studded with fluid-filled vesicles on the left dorsal hands. Histology confirmed the clinical diagnosis of neutrophilic dermatosis of dorsal hands. Unilateral presentation of neutrophilic dermatosis of dorsal hands is rarely encountered in day-to-day practice. Hence, we are reporting this case.

Keywords: Neutrophilic dermatosis of dorsal hands, Neutrophils, Sweet syndrome

# INTRODUCTION

Dr. Robert Douglas Sweet originally described Sweet syndrome in 1964, which was characterized by an acute onset of fever, leukocytosis, and tender erythematous plaques infiltrated by mature neutrophils. A localized pustular variant of Sweet syndrome where the lesions are restricted to the dorsal hands was initially described in 1995 as "Pustular vasculitis of dorsal hands" by Strutton *et al.* and later described by Galaria *et al.* in 2000 as "Neutrophilic dermatosis of dorsal hands (NDDH)."<sup>[1,2]</sup> Patients with neutrophilic dermatosis of dorsal hands develop erythematous to violaceous plaque, and they may become bullous or ulcerative. The characteristic histologic presentation is a diffuse and nodular neutrophilic infiltrate without any evidence of vasculitis. Occasionally, the dermal infiltrate can extend into the subcutis.<sup>[3]</sup> The lesions are similar to Sweet syndrome in morphology and show rapid resolution on treatment with systemic corticosteroids and dapsone.<sup>[4]</sup>

## **CASE REPORT**

A 39-year-old male presented with multiple vesicles and bullae surrounded by a violaceous border on the dorsum of the left hand for 1-month duration [Figure 1]. It began as multiple reddish-raised lesions on the dorsal aspect. There was a history of fever two days before the onset of lesions, which lasted for one week. He had associated pain and itching sensation. There is no history of trauma, insect bite, or any drug intake.

On examination, the patient was febrile. Dermatological examination showed 4–5 vesicles and bullae surrounded by a violaceous border on the left dorsal hand. There was associated crusting and a central erosion. It was tender on palpation with no induration.

This is an open-access article distributed under the terms of the Creative Commons Attribution-Non Commercial-Share Alike 4.0 License, which allows others to remix, transform, and build upon the work non-commercially, as long as the author is credited and the new creations are licensed under the identical terms. ©2024 Published by Scientific Scholar on behalf of Journal of Skin and Sexually Transmitted Diseases

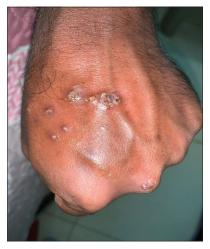

**Figure 1:** Vesicles and bullae surrounded by a violaceous border on the left dorsal hand.

With the details mentioned above, we considered differential diagnosis of localized neutrophilic dermatosis, insect bite reaction, and secondary pyoderma.

Blood hemogram showed a total leukocyte count of  $11.4 \times 10^{9}$ /L with 61% neutrophils, 30% lymphocytes, and raised erythrocyte sedimentation rate and C-reactive protein. Pus culture and sensitivity were done to rule out secondary pyoderma, which was sterile. Tzanck test showed the presence of neutrophils. To confirm the diagnosis, a punch biopsy was taken which showed dermal edema along with diffuse infiltrate composed of predominantly neutrophils with lymphocytes and eosinophils [Figures 2 and 3].

Thyroid function test and rheumatoid factor were found to be within normal limits. There malignancy or inflammatory bowel disease and patient did not consent for further investigations.

All the features confirmed the diagnosis of neutrophilic dermatosis of dorsal hands, which is a recently described entity. Azithromycin 500 mg OD was given for a 7-day duration but did not show any response. It was changed to dapsone 100 mg once daily, and it showed marked improvement in 2 weeks. The treatment was continued for two months, following which there was complete resolution of lesions.

#### DISCUSSION

Strutton *et al.*, in 1995, described violaceous papulonodules on the radial aspect of dorsal hands in six women. The histopathological picture was that of neutrophilic dermatosis and leukocytoclastic vasculitis. He proposed the term "pustular vasculitis of hands."<sup>[2]</sup> In 2000, Galaria *et al.* introduced the term neutrophilic dermatosis of hands after clinical and histopathological examination of three similar

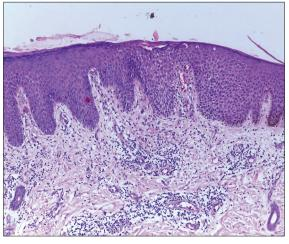

**Figure 2:** Dermal edema along with diffuse infiltrate composed of predominantly neutrophils with lymphocytes and eosinophils.

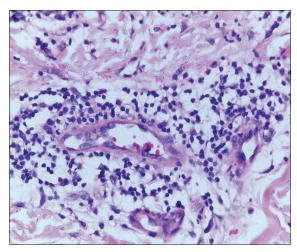

**Figure 3:** Perivascular infiltrate composed predominantly of neutrophils with few lymphocytes and eosinophils.

patients with lesions limited to the hands. These lesions lacked true vasculitis.  $\ensuremath{^{[3]}}$ 

The pathogenesis of this condition remains to be elucidated. It could result from a hypersensitivity reaction to either bacterial, viral, or tumor antigens, causing modifications in cell signaling and cytokine production, which further increase the production and migration of neutrophils toward the skin and tissues.<sup>[5]</sup> Elevation in the levels of granulocyte colony-stimulating factor has also been reported.<sup>[1]</sup>

Bluish or hemorrhagic papules, bullae, and nodules on the dorsal hands characterize neutrophilic dermatosis of dorsal hands. Clinical differentiation from pyoderma gangrenosum, especially the bullous variant, and pustular vasculitis is difficult.<sup>[1]</sup>

The clinicopathological characteristics of Sweet syndrome are sufficiently distinctive, which led to the development of diagnostic

criteria by Su and Liu in 1986, later modified by von den Driesch in 1994 to include the abnormal laboratory values.<sup>[67]</sup>

The diagnostic criteria include two major criteria: (1) Sudden onset eruption of tender, painful plaques or nodules and (2) neutrophilic infiltrate in the dermis without vasculitis. Both must be present to establish a diagnosis of Sweet syndrome. For diagnostic confirmation of Sweet syndrome, there should be at least two minor clinical features present; these include (1) fever >38°C, (2) illness preceded by an upper respiratory or gastrointestinal infection or associated with an underlying typical inflammatory disorder, malignancy, or pregnancy, (3) elevated white cell count with neutrophil predominance and elevated inflammatory markers, and (4) positive response to corticosteroids.<sup>[7]</sup>

NDDH is reported in association with various malignant and non malignant conditions. These include acute myelocytic leukemia, lymphoma, cancers of the lung, breast, and colon, influenza vaccine, glomerulonephritis, inflammatory bowel disease, IgA gammopathy, seropositive arthritis, sarcoidosis, infections like hepatitis C, urinary tract infection, streptococcal tonsillitis, and exposure to chemicals like thalidomide chemotherapy, fertilizers.

Histopathology holds the key to the diagnosis of the disease. There is a dense infiltrate of neutrophils in the dermis with papillary edema occasionally producing subepidermal vesiculation or bullae.<sup>[4]</sup> Few cases show the presence of vasculitis, which is thought to be an epiphenomenon rather than a primary immune complex-mediated disease, i.e., vasculitis occurring due to vessel wall transmigration of inflammatory cells.<sup>[8]</sup> The absence of vasculitis helps to differentiate Sweet syndrome from other neutrophilic dermatoses, such as leukocytoclastic vasculitis and erythema elevatum diutinum.<sup>[9]</sup>

NDDH responds promptly to treatment with prednisolone or dapsone.<sup>[1]</sup>

Our patient had a unilateral presentation of multiple papules and plaques superimposed with vesicles on the dorsal hands. The diagnostic criteria proposed by von den Driesch were satisfied. No specific cause for the development of lesions was identified. There was a rapid response to treatment with dapsone along with antihistamines and topical antibiotics.

## CONCLUSION

Unilateral presentation of NDDH is rarely reported in the literature. This case shows that prompt clinical recognition and management of the condition can result in rapid cure.

## Ethical approval

Institutional review board approval is not required.

#### Declaration of patient consent

Patient's consent is not required as patients identity is not disclosed or compromised.

#### Financial support and sponsorship

Nil.

#### **Conflicts of interest**

There are no conflicts of interest.

# Use of artificial intelligence (AI)-assisted technology for manuscript preparation

The authors confirm that there was no use of artificial intelligence (AI)-assisted technology for assisting in the writing or editing of the manuscript and no images were manipulated using AI.

#### REFERENCES

- Omerod AD, Hampton PJ. Neutrophilic dermatosis. In: Griffiths CE, Barker J, Bleiker T, Chalmers R, Creamer D, editors. Rook's textbook of dermatology. 9<sup>th</sup> ed. Oxford: Wiley Blackwell; 2016. p. 49.10.
- 2. Strutton G, Weedon D, Robertson I. Pustular vasculitis of the hands. J Am Acad Dermatol 1995;32:192-8.
- 3. Galaria NA, Junkins-Hopkins JM, Kligman D, James WD. Neutrophilic dermatosis of the dorsal hands: Pustular vasculitis revisited. J Am Acad Dermatol 2000;43:870-4.
- James WD, Elston DM, Rosenbach MA, Neuhaus IM, Treat JR. Erythema and urticaria. In: Andrews' diseases of the skin: Clinical dermatology. 13<sup>th</sup> ed. Netherlands: Elsevier; 2020. p. 147.
- 5. Jariwala S, Benson A, Patel P, Friedman A, Broadway K. An unusual association between sweet's syndrome and metastatic papillary follicular thyroid carcinoma. Ann Dermatol 2013;25:84-7.
- 6. Su WP, Liu HN. Diagnostic criteria for sweet's syndrome. Cutis 1986;37:167-74.
- 7. von den Driesch P. Sweet's syndrome (acute febrile neutrophilic dermatosis). J Am Acad Dermatol 1994;31:535-56.
- 8. de Vasconcelos P, Soares-Almeida L, Filipe P. Neutrophilic dermatosis of the dorsal hands in a patient with polycythemia vera. Acta Dermatovenerol Alp Pannonica Adriat. 2013;22:53-4.
- 9. Malone JC, Slone SP, Wills-Frank LA, Fearneyhough PK, Lear SC, Goldsmith LJ, *et al.* Vascular inflammation (Vasculitis) in sweet syndrome: A clinicopathologic study of 28 biopsy specimens from 21 patients. Arch Dermatol 2002;138:345-9.

How to cite this article: Joseph A, Pappen TT, Kunjukunju BP, Mathew L, Jayaprakash A. Neutrophilic dermatosis of dorsal hands: A unilateral presentation. J Skin Sex Transm Dis. doi: 10.25259/JSSTD\_57\_2023