www.jsstd.org



Original Article

Journal of Skin and Sexually Transmitted Diseases



A clinical study of idiopathic guttate hypomelanosis and its association with diabetes mellitus

S. Pradeep Nair¹, Binu Sreenivas¹

¹Department of Dermatology and Venereology, Government Medical College, Trivandrum, Kerala, India.

*Corresponding author:

S. Pradeep Nair, Department of Dermatology and Venereology, Government Medical College, Trivandrum, Kerala, India.

dvmchtvm@yahoo.co.in

Received : 02 December 2020 Accepted : 11 December 2020 Published : 14 October 2021

DOI 10.25259/JSSTD_57_2020

Quick Response Code:



ABSTRACT

Objectives: To study the clinical profile of idiopathic guttate hypomelanosis (IGH) and its association with diabetes mellitus (DM).

Materials and Methods: A 1-year descriptive study was carried out in clinically diagnosed cases of IGH. A detailed history was taken and a thorough dermatological examination was carried out in each case. Serum fasting blood sugar [FBS] and postprandial blood sugar (PPBS) levels were determined in all cases. FBS and PPBS were assessed in age- and sex-matched individuals without IGH who were included as the comparative group.

Results: There were a total of 102 patients (n = 102) with IGH in the designated study period. The male/female ratio was 1:3.08. The mean age was 36.7 years. The most common age group was 61–70 years (29, 28.4%). History of chronic sun exposure was present in 19 (18.6%). Thirty-one patients (30.4%) showed lesions affecting upper limb, lower limb, and trunk. In the present study, 23 patients with IGH had DM. In the age- and sex-matched comparative group, 19 patients had DM (18.6%). The difference was not statistically significant (P = 0.498). In the present study, 17 patients (17/23, 73.9%) with IGH and DM had 20 lesions or more, while 6 patients (6/23, 26.1%) with IGH and DM had < 20 lesions. Among the 79 non-diabetic patients with IGH, 57 (72.2%) had 20 lesions or more and 22 (27.8%) had less than 20 lesions. This was not statistically significant (P = 0.868).

Limitations: Small sample size was the major limitation.

Conclusion: There was no association between IGH and DM in this study and there was no association between number of lesions of IGH and DM.

Keywords: Idiopathic guttate hypomelanosis, Diabetes mellitus, Sun exposure

INTRODUCTION

Idiopathic guttate hypomelanosis (IGH) is a common acquired hypomelanotic disorder that usually occurs after 40 years of age and is more common in females. It usually occurs in the sun exposed areas even though covered sites like trunk can be affected.^[1] IGH manifests as multiple, discrete, hypopigmented to depigmented, guttate macules, that vary in diameter from 0.5-6 mm [Figure 1].^[2] The lesions are asymptomatic and are often only of cosmetic concern. No treatment is required and there is no definite treatment. Cryotherapy and dermabrasion may have some benefit. Diabetes mellitus (DM) is a metabolic disorder with a broad spectrum of cutaneous manifestations. IGH has been described as a non-specific cutaneous manifestation of DM.^[3] It may sometimes precede DM. Studies denoting association between IGH and DM are limited. This study focuses on the clinical profile of IGH and its association with DM.

This is an open-access article distributed under the terms of the Creative Commons Attribution-Non Commercial-Share Alike 4.0 License, which allows others to remix, tweak, and build upon the work non-commercially, as long as the author is credited and the new creations are licensed under the identical terms. ©2021 Published by Scientific Scholar on behalf of Journal of Skin and Sexually Transmitted Diseases

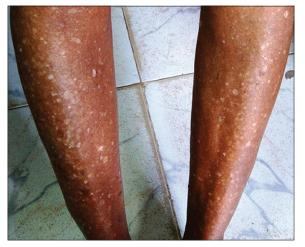

Figure 1: Hypopigmented macules of idiopathic guttate hypomelanosis in the lower limbs.

MATERIALS AND METHODS

This is a 1-year descriptive study done in a tertiary care center. The sample population included all clinically diagnosed cases of IGH in the study period attending the outpatient clinic. After getting written informed consent from individual study participant, we collected detailed history and carried out a thorough dermatological examination. The duration, gender, age, and occupation were the main demographic data recorded. Each study participant was specifically asked about personal or family history of DM and family history of IGH. We noted the size, number and distribution of lesions of IGH.

We evaluated serum fasting blood sugar (FBS) level after overnight fasting of 12 h and postprandial blood sugar (PPBS) level, 1 $\frac{1}{2}$ h after meals, in all patients. The standard values taken were FBS 126 mg% and PPBS 200 mg% as per American Diabetic Association.^[4]

Age- and sex-matched individuals without IGH were taken as the comparative group. After written informed consent, FBS and PPBS levels of controls were assessed.

The data collected were analyzed in terms of mean, frequency, and percentage. The Chi-squared test was applied to note if there was any statistically significant difference between the study group and the comparative group and P < 0.05 was considered as statistically significant.

Permission to conduct this study was granted by the Institutional Ethics Committee of this tertiary care center.

RESULTS

There were a total of 102 patients (n = 102) with IGH in the designated study period. An equal number (n = 102) of ageand sex-matched individuals were taken for the comparative
 Table 1: Demographic features of patients with idiopathic guttate hypomelanosis.

Demographic feature	Frequency (percentage)	
Gender		
Male	25 (24.5)	
Female	77 (75.5)	
Age group in years		
<20	2 (2)	
21-30	2 (2)	
31-40	9 (8.8)	
41-50	26 (25.5)	
51-60	26 (25.5)	
61–70	29 (28.4)	
>70	8 (7.8)	
Occupation		
Unemployed	4 (3.9)	
Manual laborer	6 (5.9)	
Skilled	11 (10.8)	
Business	5 (4.9)	
Homemaker	56 (54.9)	
Others	20 (19.6)	

group. The demographic details of the study group are given in Table 1. The male/female ratio was 1:3.08. The age of the patients ranged from 15 to 78 years. The mean age was 36.7 years. The most common age group was 61-70 years (29, 28.4%). Majority of the study participants were home makers (56, 54.9%). The salient clinical features are given in Table 2. The history of DM and family history details are given in Table 3. The dermatological findings are given in Table 4. In the present study, 23 patients (22.5%) had history of DM. Fifteen (14.7%) were on oral hypoglycemic agents, 1 (0.98%) on insulin, and 7 (6.9%) were on diet control only. At the time of examination, 8 patients (7.8%) had FBS >126 mg% and 7 (6.9%) patients had PPBS >200 mg%. In the ageand sex-matched comparative group, 19 patients (18.6%) had DM [Figure 2]. This was not statistically significant (P = 0.498). Seventeen patients (17/23, 73.9%) with IGH and DM had 20 lesions or more, while six patients (6/23. 26.1%) with IGH and DM had < 20 lesions. Among the 79 non-diabetic patients with IGH, 57 (72.2%) had 20 lesions or more and 22 (27.8%) had less than 20 lesions. This was also not statistically significant (P = 0.868).

DISCUSSION

A female predominance (75.5%) was noted in this study. This is similar to the study conducted by Falabella and Whitehead *et al.*^[5,6] Since sunlight exposure is considered to be one etiological factor, we expect males to be affected more due to their greater outdoor activity. This again adds to the fact that the etiology of IGH is unclear. In this study, IGH was most commonly seen in the advancing age group

 Table 2: Clinical features in patients with idiopathic guttate hypomelanosis.

Clinical features	Frequency (percentage)
Age of onset in years	
<20	3 (2.9)
21-30	2 (2)
31-40	21 (20.6)
41-50	21 (20.6)
51-60	32 (31.4)
61–70	20 (19.6)
>70	3 (2.9)
Duration in years	
<5	73 (71.6)
6-10	24 (23.5)
11–15	2 (2)
16–20	2 (2)
>20	1 (1)
Chronic sun exposure	
Present	19 (18.6)
Absent	83 (81.4)

 Table 3: Diabetes mellitus in patients with idiopathic guttate hypomelanosis.

Diabetic status	Frequency (percentage)	
DM in person		
Present	23 (22.5)	
Absent	79 (77.5)	
Duration of DM (years)		
<10	15 (65.3)	
11-20	7 (30.4)	
21-30	1 (4.4)	
Family history of DM		
Present	32 (31.4)	
Absent	70 (68.6)	
Family history of IGH		
Present	19 (18.6)	
Absent	83 (81.4)	
DM: Diabetes mellitus, IGH: Idiopathic guttate hypomelanosis		

of 61–70 years (28.4%). This is similar to the study done by Sahoo *et al.* and Kim *et al.*^[7,8] Thus, IGH is a disease of advancing age. With advancing age, the number and size of lesions also increase. Age-related somatic mutation has been suggested as the pathological mechanism.^[9] Majority of the patients in this study were homemakers (54.9%), again indicating that sunlight may not play a role in the pathogenesis of IGH. Another fact may be that females are more cosmetically concerned and may seek medical help early. History of chronic sun exposure was present in only 18.6%. The role of chronic sun exposure in causing IGH is not supported by most studies. Only the studies by Mollet *et al.* and Whitehead *et al.* showed a relation between chronic sun exposure and IGH.^[5,10] Other studies did not show this **Table 4:** Number, size, and distribution of lesions of idiopathic guttate hypomelanosis.

Lesions of idiopathic guttate hypomelanosis	Frequency (percentage)
Number of lesions	
1–5	4 (3.9)
6–20	24 (23.5)
>20	74 (72.5)
Size of the lesions in mm	
1–5	75 (73.5)
6–10	26 (25.5)
>10	1(1)
Distribution of lesions	
Upper limb	4 (3.9)
Lower limb	24 (23.5)
Upper limb, lower limb, and trunk	31 (30.4)
Upper limb and trunk	4 (3.9)
Lower limb and trunk	9 (8.8)
Upper and lower limbs	30 (29.4)

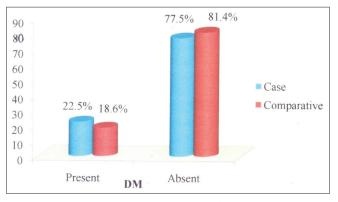

Figure 2: Chart showing comparison of diabetes mellitus in idiopathic guttate hypomelanosis patients and in the comparative group.

relation, and on the contrary, non-actinic IGH lesions were commonly seen in non-exposed skin in Black Africans. ^[11,12] In the present study, 22.5% gave a history of DM. In a study by Regunatha *et al*, only 14.4% of 500 consecutive DM patients had IGH.^[3,13] Hence, the present study and other studies in literature favor the lack of association between IGH and DM. Only 18.6% of patients in this study gave a family history of IGH. Some studies in literature have showed an increased prevalence of IGH in family members. ^[13] Although family history is seen in some studies, a strong family association was not established.

In the present study, majority of the patients (72.5%) were having greater than 20 lesions. This can be explained by the fact that most of the people in this study belonged to the elderly age group and it is a well-known fact that IGH increases with advancing age. Other studies have also corroborated this fact.^[14] About 73.5% of the patients in this

study had lesions of diameter 1–5 mm. Literature mentions that the size and number of IGH increase with the duration of the disease. The average duration of disease in this study was below 5 years, so this could explain the smaller lesions in this study. In this study, majority (30.4%) of the patients had IGH lesions involving multiple sites (trunk, upper limbs and lower limbs). Other studies reported majority of lesions in the lower limbs.^[2,5,15] In this study, 23 patients in the study group (22.5%) had DM, while 19 subjects (18.6%) in the comparative group had DM, which was not statistically significant (P = 0.489). We found no statistically significant difference between diabetics and those without DM with IGH with respect to number of lesions. Therefore, this study did not show any association between IGH and DM or between number of lesions of IGH and DM.

Limitations of the study

Sample size is small.

CONCLUSION

This study did not show any relation between IGH and sunlight exposure. Multiple sites were most commonly involved. There was no association between IGH and DM and there was no association between number of lesions of IGH and DM. Future studies with larger sample size may further bring out more information regarding IGH and DM.

Declaration of patient consent

The authors certify that they have obtained all appropriate patient consent.

Financial support and sponsorship

Nil.

Conflicts of interest

Dr. S. Pradeep Nair is on the editorial board of the Journal.

REFERENCES

- 1. Ortonne JP. Dyspigmentation of aged skin. Eur J Dermatol 2001;11:168-9.
- Shin M, Jeong K, Oh I, Choe B, Lee M. Clinical features of idiopathic guttate hypomelanosis in 646 subjects and association with other aspects of photoaging. Int J Dermatol 2011;50:798-805.
- 3. Regunatha S, Anitha B, Inamadar AC, Palit A, Devarmani SS. Cutaneous disorders in 500 diabetic patients attending diabetic clinic. Indian J Dermatol 2011;56:160-4.
- 4. American Diabetes Association. Diagnosis and classification of diabetes mellitus. Diabetes Care 2011;34 Suppl 1:S62-9.
- 5. Falabella R. Idiopathic guttate hypomelanosis. Dermatol Clin 1986;6:241-7.
- 6. Whitehead WJ, Moyer DG, Ploeg DE. Idiopathic guttate hypomelanosis. Arch Dermatol 1966;94:279-81.
- 7. Sahoo A, Singh PC, Patnaik S, Panigrahi RK. Geriatric dermatosis in southern Orissa. Indian J Dermatol 2000;45:66-8.
- 8. Kim SK, Kim EH, Kang HY, Lee ES, Sohn S, Kim YC. Comprehensive understanding of idiopathic guttate hypomelanosis: Clinical and histopathological correlation. Int J Dermatol 2010;49:162-6.
- 9. Falabella R, Escobar C, Giraldo N, Rovetto P, Gil J, Barona MI, *et al.* On the pathogenesis of idiopathic guttate hypomelanosis. J Am Acad Dermatol 1987;16:34-44.
- Mollet I, Ongenae K, Naeyaert J. Origin, clinical presentation, and diagnosis of hypomelanotic skin disorders. Dermatol Clin 2007;25:363-71.
- 11. Pagnoni A, Kligman AM, Sadiq I, Stoudemayer T. Hypopigmented macules of photodamaged skin and their treatment with topical tretinoin. Acta Derm Venereol 1999;79:305-10.
- 12. Bari AU, Rahman SB. Pigmentary skin disorders in black Africans of Sierra Leon. J Pak Assoc Dermatol 2007;17:4-10.
- 13. Falabella R. Pigmentary disorders in Latin America. Dermatol Clin 2007;25:419-30.
- 14. Grover S, Narasimhalu CR. A clinical study of skin changes in geriatric population. Indian J Dermatol Venereol Leprol 2009;75:305-6.
- 15. Savall R, Ferrandiz C, Ferrer I, Peyri J. Idiopathic guttate hypomelanosis. Br J Dermatol 1980;103:635-42.

How to cite this article: Nair SP, Sreenivas B. A clinical study of idiopathic guttate hypomelanosis and its association with diabetes mellitus. J Skin Sex Transm Dis 2021;3:162-5.