



Brief Report

# Eccrine angiomatous hamartoma – A rare painful skin tumor

Niveditha M<sup>1</sup>, Priya Prathap<sup>1</sup>, Neelakandhan Asokan<sup>1</sup>

<sup>1</sup>Department of Dermatology, Venereology and Leprosy, Government Medical College, Thrissur, Kerala, India.

**\*Corresponding author:**

Niveditha M,  
Department of Dermatology,  
Venereology, and Leprosy,  
Government Medical College,  
Thrissur, Kerala, India.

nivedithapkn@gmail.com

Received: 30 November 2023  
Accepted: 26 January 2024  
Epub Ahead of Print: 09 December 2024  
Published:

DOI  
10.25259/JSSTD\_66\_2023

Quick Response Code:



## ABSTRACT

We report a 68-year-old male with a progressively enlarging, reddish raised painful lesion on the right arm for the previous 3 years. The starch iodine test was positive, dermoscopic findings were yellowish-brown globules on an erythematous background. Biopsy from the lesion showed the presence of eccrine glands, hair follicles, and lobules of capillary sized vessels surrounding hair follicles in the dermis. On immunohistochemistry, epithelial membrane antigen (a marker for eccrine gland) and CD31 (endothelial marker) were positive. A final diagnosis of eccrine angiomatous hamartoma (EAH) was made. There should be a high index of suspicion about EAH if the skin lesions are reddish and tender with associated localized sweating.

**Keywords:** Painful, Skin tumor, Eccrine angiomatous hamartoma

## INTRODUCTION

Eccrine angiomatous hamartoma (EAH) is a rare nevoid proliferation of normal eccrine glands, small blood vessels, and occasionally other elements such as fatty tissue and pilar structures with variable clinical manifestations.<sup>[1]</sup> Here, we report a case of EAH, which presented as a painful skin tumor.

## CASE REPORT

A 68-year-old male presented to the dermatology outpatient department with a progressively enlarging, reddish raised lesion on the right arm for the previous 3 years. Over a period, similar lesions appeared adjacent to it. There was pain and increased sweating on the lesional skin. There was no history of itching or bleeding from the lesion. He had diabetes mellitus and was taking tablet metformin 500 mg for the previous 5 years. On examination, there was a well-defined, tender, reddish non-blanching plaque with a purplish hue, of 7 × 5 cm size on the right arm, with seven satellite erythematous papules of 0.3 × 0.3 to 1 × 1 cm around it [Figure 1]. On pressing, the surface of the plaque exuded drops of a transparent, colorless fluid. Starch iodine test demonstrated increased sweating on the lesional skin compared to the normal skin [Figure 2]. On dermoscopy, yellowish-brown globules on an erythematous background were noted [Figure 3].

Hemogram, liver function tests, and renal function tests were normal. Viral markers for serum human immunodeficiency virus, hepatitis B virus surface antigen and anti-hepatitis C virus were negative. Ultrasonogram of the skin and soft tissue of the right upper arm showed the presence of multiple vascular channels in the subcutaneous plane with high resistant flow in the region of the

This is an open-access article distributed under the terms of the Creative Commons Attribution-Non Commercial-Share Alike 4.0 License, which allows others to remix, transform, and build upon the work non-commercially, as long as the author is credited and the new creations are licensed under the identical terms.

©2024 Published by Scientific Scholar on behalf of Journal of Skin and Sexually Transmitted Diseases



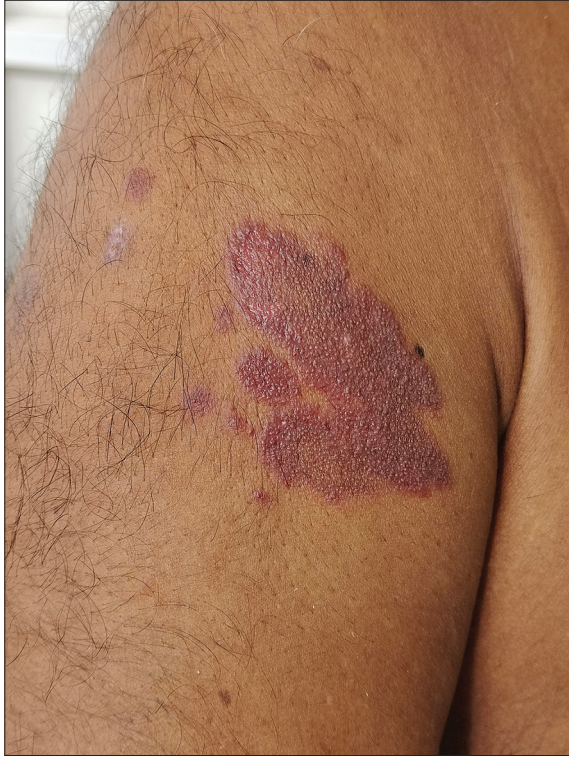

**Figure 1:** Well-defined, tender, reddish, non-blanching plaque with a purplish hue of 7 × 5 cm size on the right arm, with seven satellite erythematous papules of 0.3 × 0.3–1 × 1 cm around it.

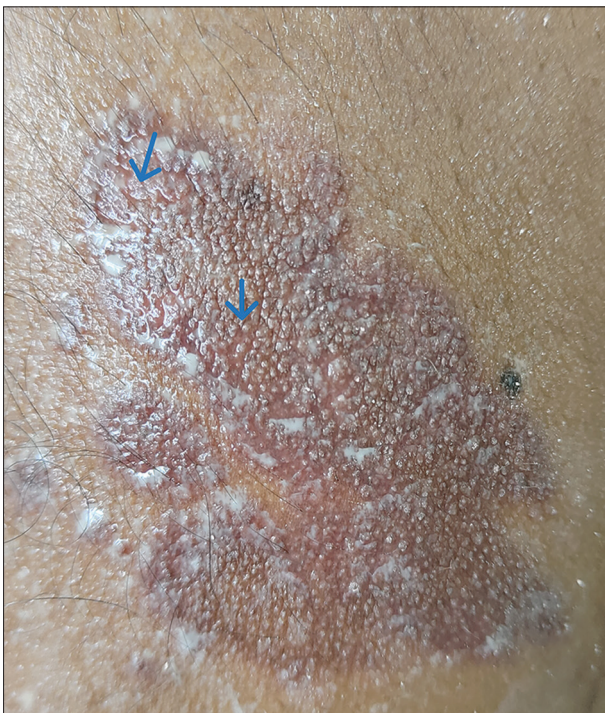

**Figure 2:** Increased sweating in lesional skin on starch iodine test (blue arrow).

plaque without extension into intramuscular space. Biopsy from the lesion showed the presence of eccrine glands, hair follicles, and lobules of capillary-sized vessels encircling hair follicles in the dermis [Figure 4]. On immunohistochemistry, epithelial membrane antigen (a marker for the eccrine gland) and CD31 (endothelial marker) were positive [Figures 5 and 6].

## DISCUSSION

The popular mnemonic for painful skin tumors is “BLEND TAN EGG”, which includes blue rubber bleb nevus,

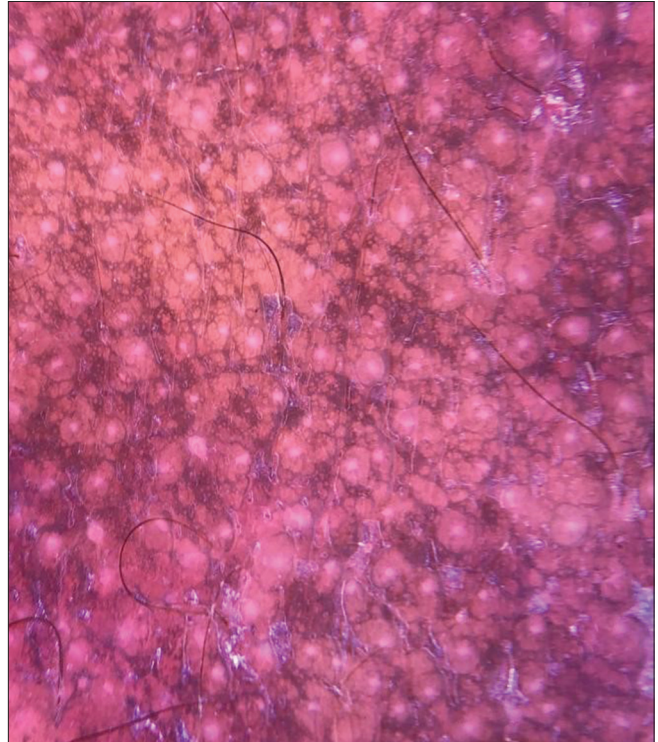

**Figure 3:** Dermoscopy showing yellowish-brown globules on an erythematous background (DermLite 4, ×10).

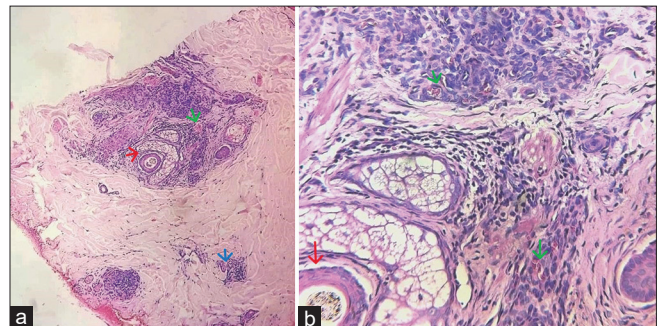

**Figure 4:** (a): Biopsy from the plaque on right arm showing eccrine glands (blue arrow), hair follicles (red arrow), and lobules of capillary-sized vessels (green arrow) encircling the hair follicle in the dermis (H&E, ×100); (b): Histopathology from the plaque on right arm showing lobules of capillary-sized vessels (green arrow) encircling the hair follicle in the dermis (H&E, ×410). H&E: Hematoxylin & eosin.





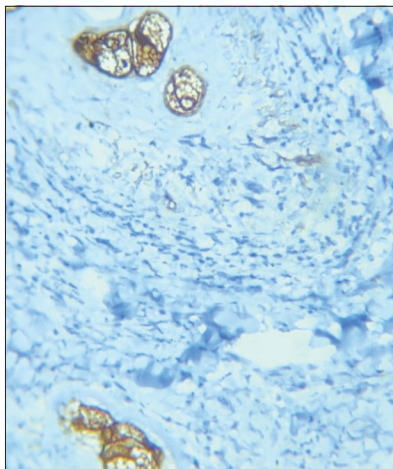

**Figure 5:** Immunohistochemistry: Epithelial membrane antigen positive (marker for eccrine gland). Biopsy from plaque on right arm cells showing positive for epithelial membrane antigen (Immunohistochemistry,  $\times 20$ ).



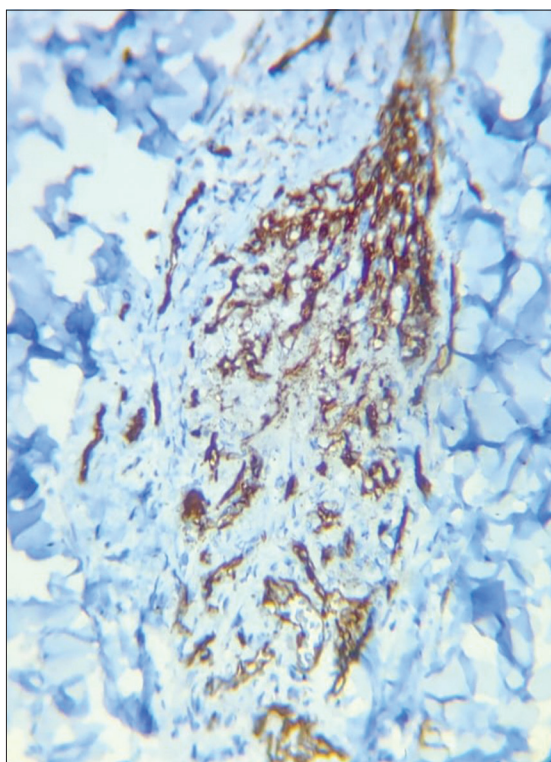

**Figure 6:** Biopsy from plaque on right arm cells showing positive for CD 31 (Immunohistochemistry,  $\times 40$ ).

leiomyoma, eccrine spiradenoma, neuroma, dermatofibroma, tufted angioma, angioliipoma, neurilemmoma, endometriosis, granular cell tumor, and glomus tumor.<sup>[2]</sup>

Among these tufted angioma and eccrine spiradenoma were considered as differential diagnosis. EAH, reactive

angioendotheliomatosis, and Kaposi sarcoma were also considered in the differential diagnosis.

EAH is a rare benign vascular tumor first described by Lotzbeck in 1859. The term eccrine angiomatous hamartoma was coined by Hyman *et al.*<sup>[3]</sup> The disease is more common in childhood, is usually solitary, and more commonly follows an acral distribution. It presents as an angiomatous lesion generally asymptomatic but can be associated with pain, focal hyperhidrosis, and hypertrichosis. There are hyperkeratotic and verrucous variants. Histologically, it is characterized by a dermal proliferation of blood vessels and well-differentiated eccrine secretory and ductal elements. EAH does not have any malignant potential nor do they resolve spontaneously. Dermoscopic patterns reported are multiple yellow, confluent nodules having a popcorn shape, in a background of erythema and linear and arborizing blood vessels (popcorn pattern)<sup>[4]</sup> and brown globules, in a background of erythema, and a pseudoreticular depigmentation around the globules (spitzoid pattern).<sup>[5]</sup>

EAH is histopathologically characterized by an increased number of eccrine glands in the superficial dermis, with blood vessels between and around the glands and ducts. Vessels vary in size but are predominantly small and lined by endothelial cells. Other areas of the dermis show smooth muscle bundles, fat cells, and focal areas of myxoid change.

In a retrospective series of EAH of ten patients by Shin *et al.*, 70% of patients experienced pain and tenderness on the lesion.<sup>[6]</sup> Lin *et al.* reported that pain (60%) was the most common features associated with EAH.<sup>[1]</sup>

Tufted angioma presents as slowly expanding, mottled, red-to-purple patches and firm plaques superimposed with papules and nodules on neck, shoulders, trunk or groins with pain, tenderness, and localized hyperhidrosis and hypertrichosis. The usual age of presentation is during infancy or childhood, with a majority of lesions arising before the age of 5 years. Histologically, it is characterized by multiple, discrete lobules of tightly packed capillaries in a cannonball pattern within the dermis and sometimes in subcutis.<sup>[2]</sup> The dermoscopic finding of tufted angioma is skin-colored to light pink structureless areas.<sup>[7]</sup>

Eccrine spiradenoma commonly presents as a painful, blue-colored, solitary nodule but may rarely present as multiple nodules or in a linear or zosteriform pattern. Histopathology of eccrine spiradenoma shows deeply basophilic stained, sharply marginated lobules lying freely in the dermis. Two types of epithelial cells are present – small cells with dark peripheral nuclei and pale cells with central nuclei. A characteristic appearance is the “blue balls” in the dermis.<sup>[2]</sup> On dermoscopy, eccrine spiradenoma shows a structureless pattern with blue clods and a vascular pattern with serpentine, branched vessels.<sup>[8]</sup>

Reactive angioendotheliomatosis present as multiple erythematous or hemorrhagic macules, papules and plaques on trunk and

limbs. Systemic associations such as bacterial endocarditis, peripheral vascular atherosclerotic diseases, cryoglobulinemia, liver and renal disease, antiphospholipid antibody syndrome, amyloidosis, and sarcoidosis can be present. Histologically, multifocal proliferation of capillaries with plump endothelial cells is present in dermis and subcutaneous tissue.<sup>[9]</sup>

Kaposi sarcoma is a multifocal endothelial proliferation caused by human herpes virus 8. Four main subtypes are classic type, endemic, iatrogenic, and acquired immunodeficiency syndrome-associated. Cutaneous lesions consist of dark blue or purple patches, plaques, or nodules, usually in extremities, ears or nose. Histologically, in the patch stage, there is a mild increase in the number of vessels, arranged horizontally, dissecting through the collagen bundles, around adnexa, and surrounding preexisting vessels, along with lymphoplasmacytic infiltrate, extravasated red blood cell, and hemosiderin deposition. The plaque stage has vessels lined by plump endothelial cells surrounded by spindle cells. In the tumor stage, there are circumscribed masses of spindle cells with slit-like spaces.<sup>[10]</sup> Bluish-reddish coloration, multicolored areas showing various colors of the rainbow spectrum, scaly surface, and small brown globules are the dermoscopic findings in Kaposi sarcoma.<sup>[11]</sup>

A final diagnosis of EAH was made based on the morphology of the lesion, starch iodine test, dermoscopic, biopsy, and immunohistochemistry findings. Treatment is indicated in EAH if there is severe pain, excessive sweating, or progressive growth, or for cosmetic concerns. Surgery is the treatment of choice. An excisional biopsy may be curative for small tumors but, a wider surgery may be needed for larger lesions. Botulinum toxin, to control excessive sweating, and polidocanol 1% (a sclerosing agent) injection into the vascular component of the tumor are other treatment options.<sup>[12]</sup>

## CONCLUSION

To conclude, we report this case because EAH is a rare cause of tender skin lesions. To the best of our knowledge, only <100 cases have been reported in the literature. The older age of onset, multiplicity of lesions, and absence of hypertrichosis are other unusual features of this case. Since pain and tenderness are common features of EAH, we suggest adding EAH to the mnemonic “BLEND TAN EGG” and changing it to “BLENDE TAN EGG.” There should be a high index of suspicion about EAH if the skin lesions are reddish and tender with associated localized sweating.

## Ethical approval

The Institutional Review Board approval is not required.

## Declaration of patient consent

The authors certify that they have obtained all appropriate patient consent.

## Financial support and sponsorship

Nil.

## Conflicts of interest

There are no conflicts of interest.

## Use of artificial intelligence (AI)-assisted technology for manuscript preparation

The authors confirm that there was no use of artificial intelligence (AI)-assisted technology for assisting in the writing or editing of the manuscript and no images were manipulated using AI.

## REFERENCES

1. Lin YT, Chen CM, Yang CH, Chuang YH. Eccrine angiomatous hamartoma: A retrospective study of 15 cases. *Chang Gung Med J* 2012;35:167-77.
2. Bhat MR, George AA, Jayaraman J. Painful tumors of the skin - from ENGLAND to LEND AN EGG to BLEND TAN EGG. *Indian J Dermatol Venereol Leprol* 2019;85:231-4.
3. Hyman AB, Harris H, Brownstein MH. Eccrine angiomatous hamartoma. *N Y State J Med* 1968;68:2803-6.
4. García-García SC, Saeb-Lima M, Villarreal-Martínez A, Vázquez-Martínez OT, López-Carrera YI, Ocampo-Candiani J, *et al.* Dermoscopy of eccrine angiomatous hamartoma: The popcorn pattern. *JAAD Case Rep* 2018;4:165-7.
5. Kelati A, Chiaverini C, Giacchero D, Ilie M, Lacour JP, Bahadoran P. Dermoscopy of eccrine angiomatous hamartoma: The spitzoid pattern. *JAAD Case Rep* 2018;4:835-6.
6. Shin J, Jang YH, Kim SC, Kim YC. Eccrine angiomatous hamartoma: A review of ten cases. *Ann Dermatol* 2013;25:208-12.
7. Viswan P, Behera B, Sethy M, Dash S, Palit A, Ayyanar P. Dermoscopic analysis of vascular malformations and tumors based upon dominant vascular dermoscopic features: A retrospective analysis from a tertiary care center of East India. *Cureus* 2022;14:e26292.
8. Tschandl P. Dermoscopic pattern of a spiradenoma. *Dermatol Pract Concept* 2012;2:39-40.
9. Calonje E. Soft tissue tumours and tumour like conditions: Reactive angioendotheliomatosis. In: Griffiths EM, Barker J, Bleiker T, Chalmers R, Creamer D, editors. *Rook's textbook of dermatology*. 9<sup>th</sup> ed. UK: WILEY Blackwell; 2016.
10. Tsai K. Kaposi sarcoma. In: Griffiths EM, Barker J, Bleiker T, Chalmers R, Creamer D, editors. *Rook's textbook of Dermatology*. 9<sup>th</sup> ed. UK: WILEY Blackwell; 2016.
11. Hu SC, Ke CL, Lee CH, Wu CS, Chen GS, Cheng ST. Dermoscopy of Kaposi's sarcoma: Areas exhibiting the multicoloured “rainbow pattern”. *J Eur Acad Dermatol Venereol* 2009;23:1128-32.
12. Batalla A, Rosón E, Flórez Á, Troncoso A, De La Torre C. Eccrine angiomatous hamartoma: A report of 2 Cases. *Actas Dermosifiliogr* 2011;102:289-92.

**How to cite this article:** Niveditha M, Prathap P, Asokan N. Eccrine angiomatous hamartoma – A rare painful skin tumor. *J Skin Sex Transm Dis*. doi: 10.25259/JSSTD\_66\_2023