

Journal of Skin and Sexually **Transmitted Diseases**



Net Case

Erythema nodosum: A harbinger of Lipschutz ulceration?

Anju Joy¹, Tiya Elizabeth John¹, Joan Felicita Samson¹, Mariam Philip¹

Department of Dermatology, Venereology and Leprosy, Dr. Somervell Memorial CSI Medical College, Karakonam, Trivandrum, India.

*Corresponding author:

Tiya Elizabeth John, Department of Dermatology, Venereology and Leprosy, Dr. Somervell Memorial CSI Medical College, Karakonam, Trivandrum, India.

tiyaelizabeth@gmail.com

Received: 28 June 2024 Accepted: 28 July 2024 EPub Ahead of Print: 29 August 2024 Published: 31 December 2024

DOI

10.25259/JSSTD_25_2024

Quick Response Code:



ABSTRACT

Diagnosis of genital ulcers can be challenging. There are various differential diagnoses including sexually and non-sexually transmitted infections, autoimmune conditions, drug reactions, and as a manifestation of systemic illness. Lipschutz ulcer is a non-venereal genital ulcer, probably an underdiagnosed condition, characterized by acute painful necrotic vulval ulcerations. We report the case of a 45-year-old female with a recurrent history of erythema nodosum (EN) who presented with vulvar ulcers two weeks after an upper respiratory tract infection. Other possible venereal and non-venereal etiologies were ruled out and lesions healed with no sequelae. Through this case report we attempt to increase awareness regarding this uncommon condition and its possible relation to EN, an entity with the same pathophysiology. The diagnostic workup for genital ulcers is extensive, but when correctly identified, treatment and reassurance provide great comfort to the patient.

Keywords: Lipschutz ulceration, Ulcus vulvae acutum, Erythema nodosum, Non-venereal genital ulcers

INTRODUCTION

The presence of an ulcer in the genitalia prompts us to think of a sexually transmitted infection. Although extremely rare, it is important to have a comprehensive approach and consider nonvenereal etiologies as well. Here, we report a case of "ulcus vulvae acutum" associated with erythema nodosum (EN).

CASE REPORT

A 45-year-old female, with a recurrent history of EN (two episodes in the past eight months), presented with an exquisitely painful vulval ulcer for one week. She gave a history of fever, cough, and sore throat two weeks before the appearance of lesions. She also noticed two tender nodules on the legs two days after the onset of genital ulcer. There was no history of recurrent orogenital ulcers, ocular involvement, or joint pain. The patient and her husband affirmed a monogamous relationship with each other. The last unprotected sexual contact was three months back.

The patient had an antalgic gait; local examination revealed a single tender ulcer of size $\sim 1 \times 1$ cm on the left labia minora with regular edges, erythematous base, and yellowish necrotic debris [Figure 1]. Upon further examination, patient had two tender violaceous nodules over the right shin and medial aspect of the left leg. General and systemic examinations were non-contributory; there was no inguinal lymphadenopathy.

This is an open-access article distributed under the terms of the Creative Commons Attribution-Non Commercial-Share Alike 4.0 License, which allows others to remix, transform, and build upon the work non-commercially, as long as the author is credited and the new creations are licensed under the identical terms. ©2024 Published by Scientific Scholar on behalf of Journal of Skin and Sexually Transmitted Diseases

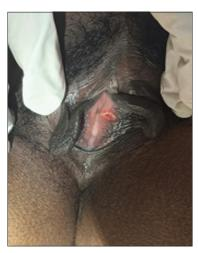

Figure 1: A single ulcer of size ~1 × 1 cm on left labia minora with regular edges, erythematous base, and yellowish necrotic debris

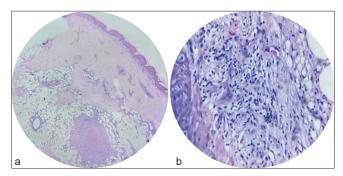

Figure 2: Punch biopsy from skin nodule (a): Scanner view (Hematoxylin and eosin stain, x4) showing septal panniculitis; (b): High power view (Hematoxylin and eosin stain, x40) showing inflammatory infiltrate of neutrophils, epithelioid cells and multinucleate giant cells with septal panniculitis.

Blood parameters and urine investigations were normal. Tzanck smear and Gram's stain were non-specific. Bacterial culture from the ulcer yielded no growth. Herpes simplex virus 1,2 immunoglobulin (Ig)M and IgG, Human Immunodeficiency Virus, Hepatitis B, Hepatitis C serology, and Venereal Disease Research Laboratory test in dilution were negative. Skin pathergy test was performed and no lesions were induced. Herpes simplex virus 1,2 IgM and IgG were repeated after two weeks which remained negative. Skin punch biopsy of the skin nodule showed septal panniculitis which was consistent with EN [Figure 2]. All possible etiologies for infective genital ulcer and recurrent EN were ruled out [Table 1].

Since the patient was extremely symptomatic, she was managed empirically with systemic antibiotics (injection ceftriaxone) and antivirals (tablet acyclovir) along with topical anesthetics and systemic analgesics while awaiting reports of the investigations. Considering herpes genitalis to be one of the most common

Table 1: Diagnostic workup. Blood investigations	Normal
e e	Normal
Urine routine and microscopy	
Gram's stain	Negative
Tzanck smear	Negative
Bacterial culture from the ulcer	No growth
Herpes Simplex Virus 1,2 IgM	Negative
and IgG (repeated at 2 weeks)	
Human Immunodeficiency Virus,	Negative
Hepatitis B, Hepatitis C serology	
VDRL in dilution	Negative
Pathergy test	Negative
Antinuclear antibody	Negative
Mantoux	Negative
Antistreptolysin O titer	Normal
Chest Xray	No significant
	abnormality
Skin punch biopsy of erythema nodosum	Septal panniculitis

causes of painful genital ulcers in a sexually active woman, she was started on antivirals. Systemic antibiotics were started as the ulcer had yellowish necrotic debris on the floor. Despite the above treatment patient showed no improvement. Two more smaller ulcers developed four days later.

Based on history, clinical presentation, exclusion of venereal and non-venereal etiologies, and non-responsiveness to usual treatment modalities, a diagnosis of Lipschutz ulcera was considered. The ulcers resolved completely after three weeks [Figure 3]. One month after healing of the Lipschutz ulcer, she had another episode of EN. All the relevant investigations were again carried out to find a cause for the recurrent EN, but none yielded any evidence of a specific cause. Our patient is being followed up for the past six months.

DISCUSSION

Lipschutz ulcers are acute onset multiple painful ulcers with erythematous border and necrotic center, common in adolescent females, though it is reported in different age groups. [1,2]

Probable etiology is hypersensitivity to viral or bacterial infection, leading to deposition of immune complexes in dermal vessels, which activates the complement system, resulting in microthrombi formation leading to deep, necrotizing, painful ulcers.[3] Organisms implicated include Epstein-Barr virus, cytomegalovirus, group A Streptococcus, toxoplasmosis, influenza A virus, and Mycoplasma pneumonia.[4] In most cases, the association with infection could not be confirmed. Ulcers resolve spontaneously in two to six weeks. Recurrence is uncommon.^[5]

Lipschutz ulcer is a diagnosis of exclusion. Histologic examination is not of diagnostic value as it is non-specific.[3]

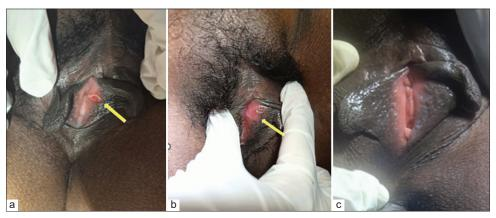

Figure 3: The ulcer (yellow arrow) at (a): Presentation; (b): After 2 weeks; (c): After 3 weeks.

Based on the literature, major and minor criteria are devised for the diagnosis. Both major and at least two minor criteria are required for diagnosis. [6,7] Our patient fulfilled two major and three minor criteria.

Major criteria

- Acute onset of one or more painful ulcers in the vulvar
- Exclusion of infectious and other non-infectious causes.

Minor criteria

- Localization of ulcer at vestibule or labia minora
- No sexual intercourse ever or within the past 3 months
- Flu-like symptoms
- Systemic infection within two to four weeks before the onset of vulvar ulcer.

Management includes symptomatic treatment with topical anesthetics and oral analgesics.

Topical and systemic corticosteroids further aid in ulcer healing.[8]

EN is the prototypic septal panniculitis^[9] seen in women during the second and fourth decade. It is characterized by tender, erythematous nodules, and plaques, over the extensor aspect of lower extremities with bruise-like changes on regression. It subsides in three to six weeks without scarring. It is a hypersensitivity to antigenic stimuli leading to immune complex formation and deposition in septal venules of subcutaneous fat.[8] Multiple treatments suggested include compression bandage and limb elevation, potassium iodide, non-steroidal anti-inflammatory drugs, and corticosteroids. [9] Few cases suggesting the existence of skin nodules similar to EN and Lipschutz ulcers are reported.[10]

CONCLUSION

After a thorough literature review, we could see that a reactive dermatosis following an upper respiratory tract infection, though not so uncommon, the occurrence of two reactive dermatoses of which one is extremely rare (Lipschutz ulcer) is unreported. The presence of two immune complex-mediated diseases in the same person within a short span, with neither having an identifiable cause and both resolving without specific treatment justifies our doubt that EN and Lipschutz ulcerations are related entities warranting follow-up.

Ethical approval

The Institutional Review Board approval is not required.

Declaration of patient consent

The authors certify that they have obtained all appropriate patient consent.

Financial support and sponsorship

Nil.

Conflicts of interest

Dr. Joan Felicita Samson is on the editorial board of the Iournal.

Use of artificial intelligence (AI)-assisted technology for manuscript preparation

The authors confirm that there was no use of artificial intelligence (AI)-assisted technology for assisting in the writing or editing of the manuscript and no images were manipulated using AI.

REFERENCES

- Vieira-Baptista P, Lima-Silva J, Beires J, Martinez-de-Oliveira J. Lipschütz ulcers: Should we rethink this? An analysis of 33 cases. Eur J Obstet Gynecol Reprod Biol 2016;198:149-52.
- Ueda Y, Kamiya K, Ohtsuki M. Reactive nonsexually related acute genital ulcers. J Gen Fam Med 2017;19:30-1.
- Pereira DA, Teixeira EP, Lopes AC, Sarmento RJ, Lopes AP. Lipschütz ulcer: An unusual diagnosis that should not be neglected. Rev Bras Ginecol Obstet 2021;43:414-6.
- Kang S, Amagai M, Bruckner AL, Enk AH, Margolis DJ, McMichael AJ, et al, editors. In: Fitzpatrick's dermatology. 9th ed. New York: McGraw-Hill Education; 2019.
- Rook A, Griffiths CE. Rook's textbook of dermatology. United States: Wiley Blackwell; 2016.
- Sacchidanand S, Savitha AS, Shilpa K, Shashi Kumar BM. IADVL text book of dermatology. 5th ed. Bhalani Publishing House; 2022.

- Cureus. Lipschütz ulcers: Classic presentation of an uncommon condition. Available from: https://www.cureus. com/articles/148325-lipschtz-ulcers-classic-presentation-ofan-uncommon-condition [Last accessed on 2024 Apr 08].
- Requena L, Sánchez Yus E. Erythema nodosum. Semin Cutan Med Surg 2007;26:114-25.
- Pérez-Garza DM, Chavez-Alvarez S, Ocampo-Candiani J, Gomez-Flores M. Erythema nodosum: A practical approach and diagnostic algorithm. Am J Clin Dermatol 2021;22:367-78.
- 10. Farhi D, Wendling J, Molinari E, Raynal J, Carcelain G, Morand P, et al. Non-sexually related acute genital ulcers in 13 pubertal girls: A clinical and microbiological study. Arch Dermatol 2009;145:38-45.

How to cite this article: Joy A, John TE, Samson JF, Philip M. Erythema nodosum: A harbinger of Lipschutz ulceration? J Skin Sex Transm Dis. 2024;6:192-5. doi: 10.25259/JSSTD_25_2024