

Net Image

## Hair in the mouth

Pradeep S. Nair<sup>1</sup>, Arya Nair Beena<sup>1</sup>

<sup>1</sup>Department of Dermatology and Venereology, Government Medical College, Trivandrum, Kerala, India.

**\*Corresponding author:**

Pradeep S. Nair,  
Department of Dermatology  
and Venereology, Government  
Medical College, Trivandrum,  
Kerala, India.

[dvmchtvm@yahoo.co.in](mailto:dvmchtvm@yahoo.co.in)

Received: 19 September 2022  
Accepted: 10 October 2022  
Epub Ahead of Print: 02 November 2022  
Published:

DOI  
[10.25259/JSSTD\\_43\\_2022](https://doi.org/10.25259/JSSTD_43_2022)

Quick Response Code:



A 48-year-old man sought help for hair “growing” in the oral cavity. According to the patient, he noted black dots on the left side of the mouth, which subsequently grew into hairs.

He was a chronic smoker and had developed a chronic, non-healing ulcer on the left buccal mucosa, which later progressed to a tumor like growth. Biopsy revealed a poorly differentiated squamous cell carcinoma. Six weeks before the onset of his current complaints, he had undergone radical excision of the buccal mucosa, hemi-mandibulectomy, and cervical lymph node dissection followed by plastic surgery reconstruction of the region with a flap derived from the left side of chest. The patient said that he had hair on the area of chest which was shaved off before raising the flap.

Examination revealed dark, coarse, and terminal hair on the left buccal mucosa, arising from an area which differed in texture from the surrounding mucosa [Figure 1]. The hair could not be removed manually, thus ruling out the possibility of ingested hair. Dermoscopy and microscopic examination of the hair confirmed the clinical findings. Flap reconstruction using hair bearing skin is known to cause hair growth on the tongue and buccal mucosa. We are planning diode laser epilation for this patient. When performing flap reconstruction, it would be advisable to select areas free of hair.



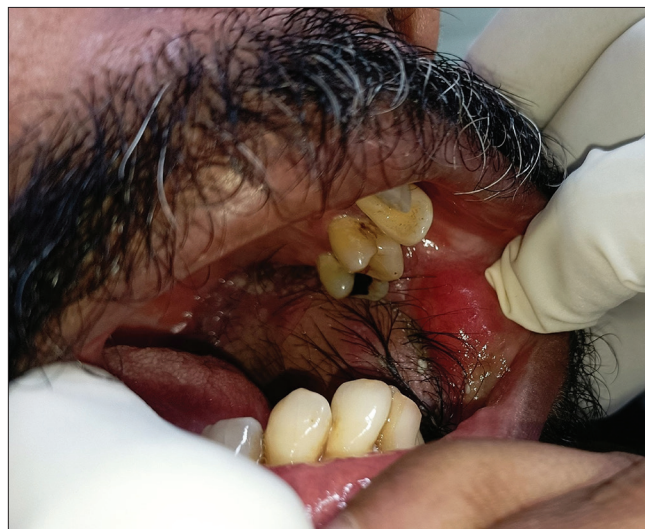

**Figure 1:** Dark, coarse, and terminal hair on the left buccal mucosa.

This is an open-access article distributed under the terms of the Creative Commons Attribution-Non Commercial-Share Alike 4.0 License, which allows others to remix, transform, and build upon the work non-commercially, as long as the author is credited and the new creations are licensed under the identical terms.

©2022 Published by Scientific Scholar on behalf of Journal of Skin and Sexually Transmitted Diseases

**Declaration of patient consent**

The authors certify that they have obtained all appropriate patient consent.

**Financial support and sponsorship**

Nil.

**Conflicts of interest**

Dr Pradeep S Nair is on the editorial Board of the journal.

**How to cite this article:** Nair PS, Beena AN. Hair in the mouth. J Skin Sex Transm Dis doi: 10.25259/JSSTD\_43\_2022.